



ARTHROSCOPY? THREE GRADES OF ARTHRITIS



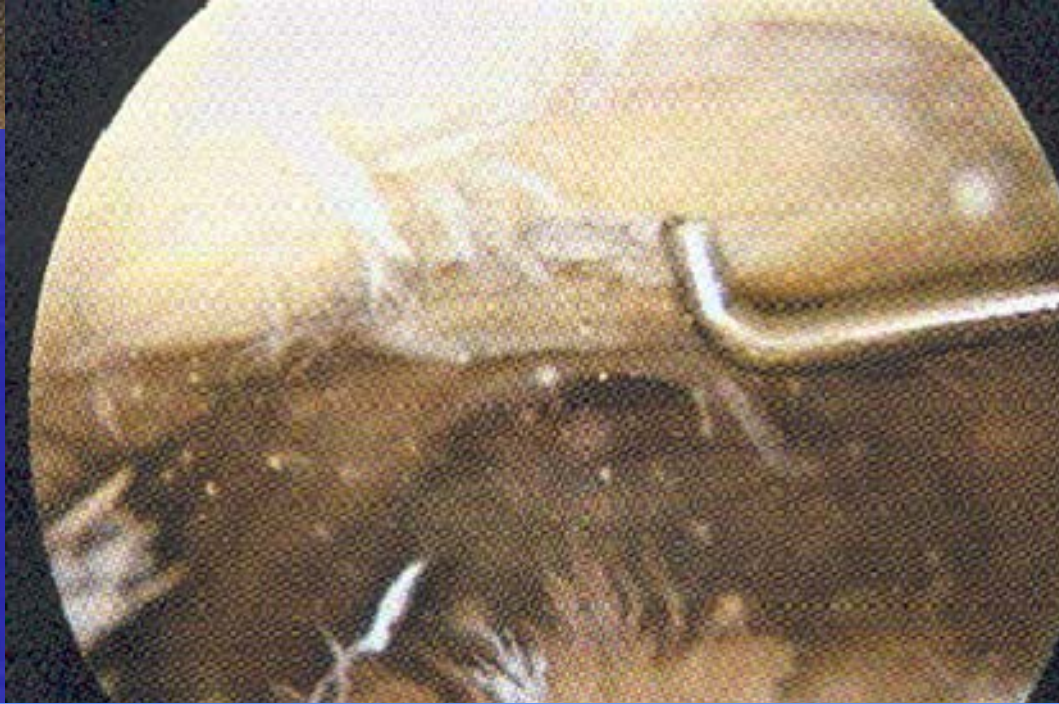

(Top-Left: small cartilage defects which respond well to treatment; Top-Right: This shows a knee that is borderline for improvement with arthroscopy; Bottom-Right: This would worsen with arthroscopy)